



# Histopathological Pattern of Ovarian Tumours – An Experience

Manzoor Ahmad Sofi<sup>1</sup>, Nusrat Bashir<sup>1</sup>, Afshan<sup>2</sup>, Arvind Khajuria<sup>3</sup>,  
Nausrat Ali<sup>1</sup>

<sup>1</sup>Department of Pathology, Government Medical College Srinagar, J&K, India 190010; <sup>2</sup>Department of Pathology, SKIMS, Medical College, Srinagar, J&K, India 190011; <sup>3</sup>Department of Pathology ASCOMS, Jammu, J&K, India.

## ABSTRACT

**Background:** Ovarian neoplasms exhibit a wide variation in structure and biological behaviour. There are numerous types of ovarian tumours, and over all they fall into benign, borderline, and malignant categories. Ovarian carcinoma represents the sixth most common female cancer and the fourth leading cause of death due to cancers in women.

**Aims:** To study the clinical presentation and pathological patterns of ovarian tumours.

**Materials and Methods:** The clinicopathological study was at ASCOMS Sidra Jammu, in the department of pathology. This was a prospective observational study conducted over a period of 1 year (Nov 2014 to Oct 2015).

**Results:** A total of 189 cases of ovarian lesions were studied, of which 119 were neoplastic and 70 were non-neoplastic. Maximum cases 26.1% were reported in the age group of 41-50 years. Among 70 non-neoplastic lesions, luteal cyst was commonest comprising 48.5% of total non-neoplastic lesions. Of 119 neoplastic lesions 56.3% were benign, 1.7% were borderline and 42% were malignant. Tumours were classified as per WHO classification 2003. The surface epithelial group formed the largest group constituting 74.8% of all the ovarian neoplasms, followed by germ cell tumours (16%), metastatic tumours (5.9%), sex cord stromal tumours (1.7%) and miscellaneous (0.84%). Among the individual neoplasms, serous tumours were the commonest (59.7%), followed by teratomas (13.4%). One case each of endometrioid carcinoma, clear cell carcinoma, mixed epithelial carcinoma, thecoma, fibroma, yolk sac tumour, struma ovarii and lymphangioma was also reported in the present study.

**Conclusion:** Ovary is a frequent site of primary and metastatic tumors. Due to its complex structure, primary ovarian neoplasms are of diverse histological types. Our observations and results proved to be valuable baseline information regarding patterns of ovarian tumors in our population. More studies, to define the risk factors in our population and to identify specific etiological factors, are recommended.

**Key Words:** Ovarian, Histopathology, Neoplasms

## INTRODUCTION

Ovaries are paired pelvic organs that lie on either side of the uterus close to lateral pelvic wall, behind the broad ligament and anterior to the rectum<sup>1</sup>. During the reproductive period, their average size is 4 x 2 x 1 cm, and their average weight is 5 to 8g; after menopause, they shrink to one half or less of this size<sup>2</sup>. Ovarian neoplasms exhibit a wide variation in structure and biological behaviour<sup>3</sup>. There are numerous types of ovarian tumours, and over all they fall into benign, borderline, and malignant categories<sup>4</sup>. Benign ovarian cysts may occur at any point in life but they are most common

during child bearing age and constitute about 90% of ovarian tumours. These occur mostly in young women between the ages of 20 and 45 years, borderline tumours occur at slightly older ages. Malignant tumours are more common in older women, between the ages of 45 and 65 years<sup>5</sup>. Ovarian carcinoma represents the sixth most common female cancer and the fourth leading cause of death due to cancers in women<sup>6</sup>. It varies widely in frequency among different geographic regions and ethnic groups, with a high incidence in Northern Europe and low incidence in Japan<sup>7</sup>. In United States it accounts for 4% of all cancer in women and 5% of estimated cancer deaths. In Eastern India, the fourth most frequent

### Corresponding Author:

Dr. Nusrat Bashir, Lecturer, Department of pathology, Government medical college, Srinagar, J&k, India, 190010.  
Contact no: 9419029270; Email: bashirnusrat@gmail.com

ISSN: 2231-2196 (Print)

ISSN: 0975-5241 (Online)

Received: 16.02.2018

Revised: 19.03.2018

Accepted: 25.04.2018

reported malignancy in females was ovarian<sup>8</sup>. Asian countries and Japan have rates of 2–6.5 new cases per 100,000 women per year<sup>9</sup>. The majority of cases are sporadic, and only 5-10% of ovarian cancers are familial<sup>7</sup>. A number of epidemiologic studies have evaluated a variety of risk factors for ovarian tumour. To date, these risk factors include: age-chronic inflammation and non-steroidal anti-inflammatory drug (NSAID) use, diet, ethnicity, hysterectomy, infertility, drug use, obesity, low parity, smoking, and talc use/asbestos exposure. Use of combined oral contraceptive pills is a protective factor. According to the National Cancer Institute (NCI), a woman without a family history of ovarian cancer has a 1 in 55 life time chance of developing ovarian cancer<sup>10</sup>. This risk increases 10-fold when known familial/hereditary conditions exist<sup>11</sup>. As such, patients with a history suspicious for a hereditary breast-ovarian cancer syndrome (BRCA1 or BRCA2) or hereditary nonpolyposis colorectal cancer syndrome, are at increased risk for development of a malignant mass<sup>12</sup>. Early diagnosis of ovarian tumours is a challenge to the gynaecologists, mainly due to the fact that symptoms in early disease are vague and non-specific<sup>5</sup>. Although some of the specific tumours have distinctive features and are hormonally active, most are non-functional and symptom free with non-specific signs until they attain a large size<sup>5</sup>. By the time an ovarian malignancy is diagnosed, about two-thirds of these have already become far advanced<sup>3</sup>. The present study is undertaken to study the frequency and diverse histomorphological patterns of ovarian lesions in this part of region. This information will hopefully help in arriving at specific diagnosis which will improve the quality of treatment and prognosis of the patient.

## MATERIALS AND METHODS

This clinicopathological study was conducted at ASCOMS sidhra Jammu, J& in the Department of Pathology. This was a prospective observational study conducted over a period of 1year (Nov,-2014- Oct , 2015).

### Inclusion criteria

All the specimens of ovarian lesions both neoplastic as well as non-neoplastic were included. The detailed clinical information of all of these patients was collected as per the proforma.

### Methodology

The specimens obtained after surgical exploration of patient were examined grossly and then sectioned by conventional method after overnight fixation by 10% formalin

Gross photographs of the specimens were taken to represent various tumour types.

Minimum of four sections from the tumour were taken.

The tissue was processed as per standard procedure. The lesions were studied and classified as per the WHO classification of ovarian tumours (2003). Microphotographs of tumours were taken to represent various histological variants of ovarian tumours.

## RESULTS

The present study was a one year prospective observational study conducted in the Department of Pathology at ASCOMS Jammu from Nov 2014 to Oct , 2015.

A total of 189 cases of ovarian lesions were studied, of which 119 were neoplastic and 70 were non-neoplastic. Of the 119 neoplastic ovarian specimens evaluated, 67 (56.30%) harboured benign ovarian tumour; 2 cases (1.70%) were having borderline tumours whereas 50 cases (42.0%) had malignant lesions. (Table-1). The ages of patients ranged from 1 month to 70 years. Maximum cases, 31 (26.1%) were reported in the age group of 41-50 years. Malignant tumours presented in higher age group than benign tumours. 58.2% of benign ovarian neoplasms were seen in patients less than 40 years of age where as 58% of malignant neoplasms were seen in patients more than 40 years of age. Non-neoplastic lesions occurred in all groups but majority occurred in the age group of 20-40 years, accounting for 68.6%.

The commonest symptom with which the patients presented was abdominal pain/discomfort, 77 cases (64.7%). Abdominal swelling/distension was present in 64 patients (53.8%). Ascites was seen in 26 patients (21.8%). All the cases with ascites were associated with malignancy except for one benign mucinous cystadenoma (Fig-1a, Fig1b) which had ruptured. Associated menstrual disturbances in the form of amenorrhea, polymenorrhea, dysmenorrhea and metrorrhagia were seen in 8.4% of cases. (Table-2). Among non-neoplastic cases majority, 30 (42.6%) were asymptomatic and came to attention when being investigated for an unrelated condition. Among the symptomatic cases majority presented with pain (40%) followed by Pain with menstrual irregularity (8.6%). The occurrence of ovarian tumour is more among nulliparous (25.2%) and those with parity of less than 3 (49.6%) as compared to those with parity of more than three (25.2%). Out of 119 cases 101 cases (84.9%) had unilateral involvement. Of these, right sided tumours, 71 cases (59.7%) were more common than left sided tumours, 30 cases (35.7%). There were 18 cases (15.1%) which were having bilateral ovarian involvement. Among the benign tumours 63 cases (94.0%) were unilateral and 4 cases (6%) were bilateral. Thirty six (72%) malignant tumours had unilateral involvement with 25 cases (50%) showing right sided involvement. Bilateral involvement was seen in 14 cases (28%)

The frequency of bilateral tumours was more for malignant tumours i.e. 14 cases (11.8% of all the ovarian neoplasms)

while 4 cases (3.4% of all ovarian neoplasms) were benign. For non-neoplastic lesions majority of the cases, 88.6%, were unilateral. About 60% of the total non-neoplastic tumours were on the right size and 28.6% were on the left. Bilateral tumours comprised 11.4% of the total non-neoplastic lesions.

Most commonly occurring malignant lesion was serous cystadenocarcinoma (7 cases), comprising 38.9% of bilateral ovarian neoplasms. The most common benign lesion was benign serous cystadenoma (2 cases), comprising 11.1% of bilateral ovarian neoplasms. On gross examination tumours ranged in size from 1 to 30 cm with majority, 76 (63.8%) falling in the range of 1-10 cm. The smallest tumour measured 1x1x1cm in size and was diagnosed as benign serous cystadenoma. The largest tumour measured 30x25x22 cm and was reported as benign mucinous cystadenoma (Fig 2a, Fig 2b). Out of 119 neoplastic lesions 49.6% were cystic neoplasms, 16.8% were solid and 33.6% showed mixed consistency. Among non-neoplastic tumors 94.3% of the cysts ranged in size from 1-10 cm. Minimum size of the tumour was 2.5cm and maximum was 15 cm. Tumours arising from the surface epithelium formed the largest group, 89 cases comprising 74.8% of total ovarian neoplasms. These were followed by 19 cases of Germ cell tumours (16.0%). 2 cases (1.7%) were reported as sex cord stromal tumour. 7 cases (5.9%) of metastatic ovarian tumour were also reported. Benign surface epithelial tumours constituted 73.1% of all benign neoplasms and its malignant counterpart constituted 76.0% of all malignant neoplasms. Table -3 shows detailed analysis of histopathological pattern of ovarian neoplasms in our study as per WHO system(2003).

## DISCUSSION

The ovary is a frequent site for both primary and metastatic tumours. Due to its complex structure, the neoplasms arising from the ovary inherit a wide spectrum of histogenesis, clinical behaviour and histological types. In recent years, WHO (2003) has proposed a classification for tumours of the ovary based upon its histogenesis. Wider application of this classification has made the clinicopathological data more meaningful.

The observations and analysis of the present study provide a fair insight into the clinical presentation and histopathological pattern of ovarian tumours. The current study presents the data on 189 consecutive cases of ovarian lesions diagnosed in the Department of Pathology, from a tertiary care centre over a period of 1 year (Nov, 2014 to Oct, 2015). Out of 189 cases of ovarian lesions studied, 119 were neoplastic and 70 were non-neoplastic. Out of 119 neoplastic ovarian lesions, 67 i.e. 56.30% were labelled as benign, 2 i.e. 1.7% as borderline and 50 i.e. 42.0% as malignant.

Present study is comparable to the studies done by Gupta SC, et al (1986)<sup>21</sup> and Ahmed Z, et al<sup>13</sup>. Yasmin S, et al (2008)<sup>14</sup> reported lesser incidence of malignant tumours as compared to present study.

In the present study patients ranged in age from 1 month to 70 years, with peak incidence in 3<sup>rd</sup> and 4<sup>th</sup> decade i.e., 51 cases (42.8%).

Our study is in concordance with study done by Pilli, et al (2001)<sup>15</sup> and Ramchandran G, et al (1972)<sup>16</sup> where incidence of ovarian neoplastic lesions was more common in 21-40 years of age group. Kar T, et al (2005)<sup>17</sup> reported highest incidence of ovarian tumours in 41-60 years of age group.

Age distributions among benign borderline and malignant ovarian tumours seen in the present study were compared with other studies. In our study, the majority of benign tumours occurred in the age group of 20-39 years. This finding is consistent with the studies by Ramchandran G, et al<sup>16</sup> and Mehta and Purandare<sup>18</sup>.

Majority of the malignant tumours in the current study were seen in the age group of 40-60 years which is comparable to study done by Ramchandran G, et al<sup>16</sup>, Mehta and Purandare (1964)<sup>18</sup> and Arab M, et al<sup>19</sup>.

Commonest mode of presentation in our study was abdominal discomfort / pain i.e. 64.7%. Abdominal distension/swelling was observed in 52.0% of patients. Many of the patients had a combination of symptoms. Other symptoms observed were menstrual disturbances, gastrointestinal symptoms and urinary symptoms

Our study concorded well with studies done by Pilli, et al<sup>15</sup> and Yasmin S, et al<sup>14</sup> where pain abdomen was the commonest symptom followed by abdominal mass. Ascites was seen in 21.8% of patients. Similar observation was also made in the above mentioned studies.

Out of total 119 cases in our study, 101 were unilateral and 18 were bilateral.

The present study is concordant with the study done by Prabhakar and Maingi<sup>20</sup>. Among unilateral neoplasms right sided lesions (59.7%) were more common compared to left sided tumours. The results were comparable with the study done by Ramchandran G, et al<sup>16</sup> who reported 46.04% incidence of right sided lesions.

Out of 18 bilateral cases, 14 (77.8%) were malignant and 4 (22.2%) were benign. None of borderline tumour was bilateral. This is comparable to the findings of former workers. In the study done by Prabhakar and Maingi<sup>20</sup> 75.9% of bilateral ovarian neoplasms were malignant. These observations indicate a greater association of bilaterality with malignant tumours than with benign or borderline tumours.

Histologically, 119 neoplastic ovarian lesions were classified according to WHO classification. Relative percentage of different histological types of ovarian tumours compared with other studies is shown in the table

Present study conforms to the patterns observed by Kar T, et al <sup>17</sup>, Pilli, et al <sup>15</sup>, and less with Gupta SC, et al <sup>21</sup> who comparatively reported higher incidence of germ cell tumours.

In the present study, out of 119 neoplastic lesion 59% (49.6%) were cystic, 20 (16.8%) were solid and 40 (33.6%) had mixed consistency.

Observations in the present study are closer to those made by Couto F <sup>22</sup> than with those made by Gupta SC, et al (1986) <sup>21</sup>

Majority of the benign tumours had cystic consistency (88.1%) and majority (64%) of malignant neoplasm had mixed consistency.

Among the individual neoplasms, serous tumours were the commonest (59.7%), followed by teratomas (13.4%), mucinous tumours (12.6%), metastatic tumours (5.9%) and dysgerminomas (1.7%). One case each of endometrioid carcinoma, clear cell carcinoma, mixed epithelial carcinoma, thecoma, fibroma, yolk sac tumour, struma ovarii and lymphangioma (Fig-4) was also reported in the present study. Table 4 shows relative percentage of different histological types of ovarian tumours in different studies and present study.

Among 70 non-neoplastic lesions, luteal cyst was commonest comprising 48.5% of total non-neoplastic lesions. Follicular cyst comprised 34.3% and endometriotic cysts comprised 17.1% of non-neoplastic lesions.

## CONCLUSION

Ovary is a frequent site of primary and metastatic tumors. Due to its complex structure, primary ovarian neoplasms are of diverse histological types. Our observations and results proved to be valuable baseline information regarding patterns of ovarian tumors in our population. More studies, to define the risk factors in our population and to identify specific etiological factors are recommended.

## REFERENCES

- Kurman RJ, Ellenson LH and Ronnett BM. *Bluestein's pathology of the female genital tract*. 6<sup>th</sup> edition. Springer New York Dordrecht Heidelberg London. 2011.
- Rosai and Ackerman's *Surgical Pathology*. 10<sup>th</sup> edition, Elsevier. 2011. P.1553-1606.
- Howkins & Bourne. *Shaw's Text Book of Gynaecology*, 15<sup>th</sup>. Elsevier, A division of Reed Elsevier India Pvt. Ltd., 2011. Chapter 28, 29: p. 367-431.
- Ellenson LH, Edyta C and Pirog. *The female genital tract*. Robbins and Cotran *Pathologic Basis of Disease*. 8<sup>th</sup> edition., Elsevier, A division of Reed Elsevier India Pvt. Ltd., 2010. Chapter 22: p. 1005-1063.
- Wasim T, Majrooh A, Siddiq S. Comparison of clinical presentation of Benign and Malignant Ovarian Tumours. *J Pak Med Assoc*. 2009; 59:18-21.
- Tortolero L, Mitchell FM, Rhodes HE. Epidemiology and screening of ovarian cancer. *Obstetric Gynecologic Clin North Am* 1994; 21:63-75
- Holschneider CH and Berek JS. Ovarian cancer: Epidemiology, biology, and prognostic factors. *Seminars in Surgical Oncology*. 2000; 19: 3-10.
- Sen U, Sankaranarayanan R, Mandal S, Ramanakumar AV, Parkin DM, Siddiqi M. Cancer patterns in Eastern India: The first report of Kolkata Cancer Registry. *Int J Cancer* 2002; 100:86-91.
- Murad A. Ovulation induction and ovarian tumours: the debate continues. *J Pak Med Assoc* 1998 ; 48:353-6.
- Ries LAG, Young JL, Keel GE, Eisner MP, Lin YD, Horner M-J, editors. *SEER Program*, NIH Pub. No. 07-6215. National Cancer Institute; Bethesda, MD: 2007. *SEER Survival Monograph: Cancer Survival Among Adults: U.S. SEER Program, 1988-2001, Patient and Tumour Characteristics*.
- Pike MC, Pearce CL, Peters R, Cozen W, Wan P, Wu AH. Hormonal factors and the risk of invasive ovarian cancer: a population-based case-control study. *Fertility and Sterility*. 2004; 82: 186-95
- Elit L, Esplen MJ, Butler K, Narod S. Quality of Life and Psychosocial Adjustment after Prophylactic Oophorectomy for a Family History of Ovarian Cancer. *Familial Cancer*. 2001; 1:149-56.
- Ahmed Z, Kayani N, Hassan SH, Muzaffar S, Gill MS. Histological patterns of ovarian neoplasms. *J Pak Med Assoc*. 2000; 50:416-9.
- Yasmin S, Yasmin A, Asif M: Clinicohistological pattern of ovarian tumours in Peshawar Region. *J Ayub Med Coll Abbottabad* 2008; 20: 11-13.
- Pilli GS, Suneeta KP, Dhaded AV, Yenni W: Ovarian tumours. A study of 282 cases. *J Indian Med Assoc*. 2002; 100 :420,423-24, 447.
- Ramachandran G, Harilal KR, Chinnamma K, Thangavelu H. Ovarian neoplasms- A study of 903 cases. *J Obstetric Gynecologic India*. 1972; 22:309-315.
- Kar T, Kar A, Mohapatra P C. Intra-operative cytology of ovarian tumours. *J Obstetric Gynecologic India*. 2005; 55 : 345-349.
- Mehta RC, Purandare BN: Clinicopathological study of 149 cases of ovarian neoplasms. *J Obstetric Gynaec India*. 1964; 14: 532-542.
- Arab M, Khayamzadeh M, Tehranian A, Tabatabaefar M, Hosseini M, Anbiaee R, Golfam F, Akbari ME, et al. Incidence rate of ovarian cancer in Iran in comparison with developed countries. *Indian J of Cancer*. 2010 ; 47; 322-7.
- Prabhakar BR, Maingi Kalyani: Ovarian tumours. Prevalence in Punjab. *Indian J Pathol Microbiol*. 1989; 32: 276-81.
- Gupta GC, Singh PA, Mehrotra TN, Agarwal R: A clinicopathological study of ovarian tumours. *Indian J Pathol Microbiol*. 1986; 29: 354-62
- Couto F, Nadkarni NS, Rebello MJ. Ovarian Tumours in Goa: A clinicopathological study. *J Obstetric Gynaec India*. 1993; 43:408-12.

**Table 1: Showing distribution of benign, borderline and malignant ovarian neoplasms (n=119)**

Benign		Borderline		Malignant	
No.	%age	No.	%age	No.	%age
67	56.30	2	1.70	50	42.00

**Table 2: Showing Distribution of patients of Ovarian Neoplasms according to their Mode of Presentation.**

Symptoms*	Tumour type			Total
	Benign	Borderline	Malignant	
Pain/abdominal discomfort	41	1	35	77
Abdominal distension/lump	24	1	39	64
Ascites	1	0	25	26
Menstrual disturbance	7	0	3	10
G.I. symptoms	1	0	3	4
Urinary symptoms	2	0	1	3
Generalized weakness	0	0	5	5
Incidental finding	10	0	0	10

P = 0.000

\*patients presented with multiple symptoms.

**Table 3: Showing detailed analysis of Ovarian Neoplasms as per WHO classification (2003)**

Histological type	No.	%age	Age (range) in years	Size (cms)	Consistency			Laterality	
					Cystic	Solid	Mixed	U/L	B/L
<b>1. Surface epithelial tumour</b>	89	74.8%	11 – 70	1 – 30	46	10	33	76	13
A. Serous tumours	71	59.7%	11 – 70	1 – 28	39	9	23	62	9
a) Benign	42	35.3%	11 – 70	1 – 26	39	0	3	40	2
Cystadenoma	39	32.8%	11 – 70	1 – 23	39	0	0	37	2
Cystadenofibroma	3	2.5%	18 – 55	7 – 26	0	0	3	3	0
b) Borderline	2	1.7%	23 – 29	9 – 15	0	0	2	2	0
c) Malignant	27	22.7%	17 – 65	4 – 28	0	9	18	20	7
B. Mucinous tumours	15	12.6%	25 – 65	6 – 30	7	0	8	12	3
a) Benign	7	5.9%	35 – 65	6 – 30	7	0	0	7	0
b) Borderline	0	0%	0	0	0	0	0	0	0
c) Malignant	8	6.7%(Fig-3b)	25 – 60	7 – 21	0	0	8(Fig3a)	5	3
C. Endometrioid carcinoma	1	0.84%	48	10	0	1	0	1	0
D. Clear cell carcinoma	1	0.84%	60	4 & 3	0	0	1	0	1
E. Mixed epithelial carcinoma	1	0.84%	45	6	0	0	1	1	0
2. Lipiod cell tumour	0	0%	0	0	0	0	0	0	0
3. Sex cord stromal tumour	2	1.7%	28 – 55	8 – 12	0	2	0	2	0
A. Granulosa cell tumour	0	0%	0	0	0	0	0	0	0
B. Thecoma	1	0.84%	55	14	0	1	0	1	0
C. Fibroma	1	0.84%	28	8	0	1	0	1	0
D. Sertoli leydig cell tumour	0	0%		0	0	0	0	0	0
4. Germ cell tumour	19	16.0%	0.8 – 45	3 – 26	12	3	4	18	1
A. Dysgerminoma	2	1.7%	15 – 18	11 – 26	0	2	0	2	0

B. Yolk sac tumour	1	0.84%	12	9	0	1	0	1	0
C. Teratoma	16	13.4%	0.08 – 45	3 – 19	12	0	4	15	1
a) Mature	14	11.8%	0.08 – 42	3 – 19	12	0	2	13	1
b) Immature	0	0%	0	0	0	0	0	0	0
c) Monodermal( struma ovarii)	1	0.84%	45	9.5	0	0	1	1	0
d) Teratoma with squamous cell carcinoma	1	0.84%	45	12	0	0	1	1	0
5. Gonadoblastoma	0	0%	00	0	0	0	0	0	0
6. Miscellaneous( Soft tissue tumour not specific to ovary)	1	0.84%	55	22 & 5	1	0	0	0	1
Lymphangioma	1	0.84%	55	22 & 5	1	0	0	0	1
7. Metastatic tumours	7	5.9%	25 – 57	2 – 12	0	5	2	4	3
8. Mixed epithelial and sex cord stromal tumour	1	0.84%	21	22	0	0	1	1	0

**Table 4: Relative percentage of different histological types of ovarian tumours in different studies and present study.**

S. No.	Authors (year)	Epithelial	Tumour type			
			Sex Cord Stromal	Germ cell	Metas-tatic	Mixed
1.	Gupta SC, et al (1986) <sup>(67)</sup>	54.70%	7.06%	31%	6.18%	0.88%
2.	Pilli GS, et al (2002) <sup>(84)</sup>	71%	7%	21%	0.7%	0%
3.	Kar T, et al (2005) <sup>(89)</sup>	79%	1.5%	16%	1.2%	0%
4.	Momtahn S, et al (2009) <sup>(91)</sup>	78.4%	3.6%	12.8%	-	-
5.	Present study (2015)	74.8%	1.7%	16%	5.9%	0.8%



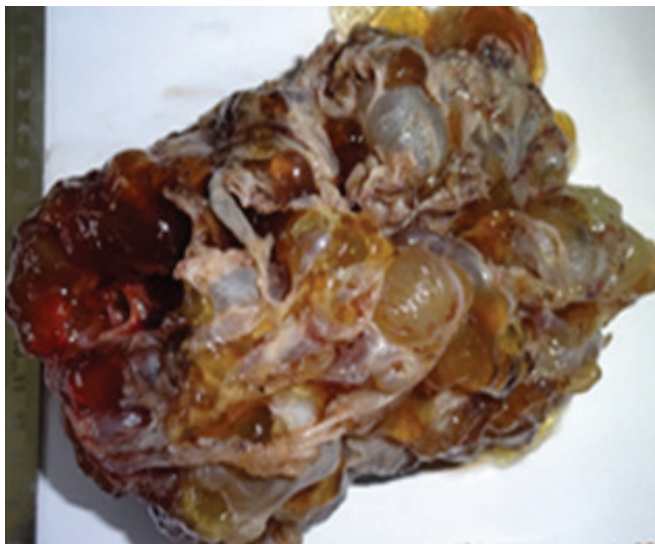

**Figure 1a:** Mucinous cystadenoma. Gross photograph showing multiloculated mucin filled cysts.



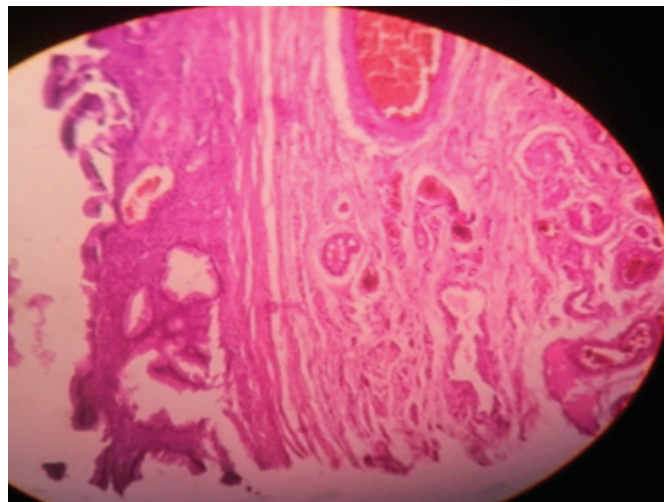

**Figure 1b:** Mucinous cystadenoma. Photomicrograph showing cyst wall lined by columnar cells with basally placed nucleus and apical mucin. (H&E).



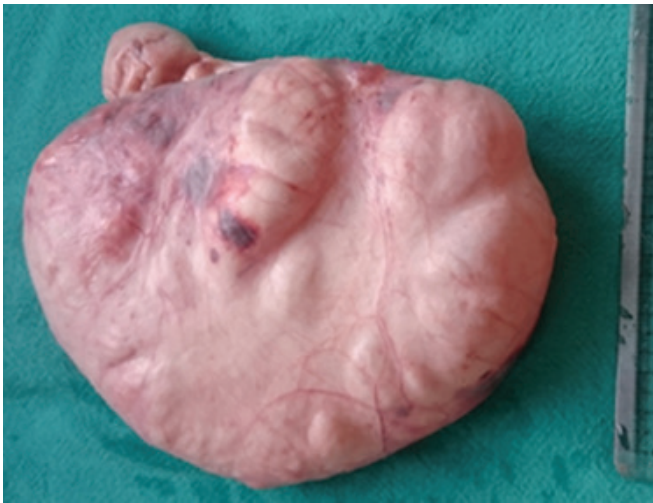

**Figure 2a:** Serous cyst adenoma.Gross photograph.



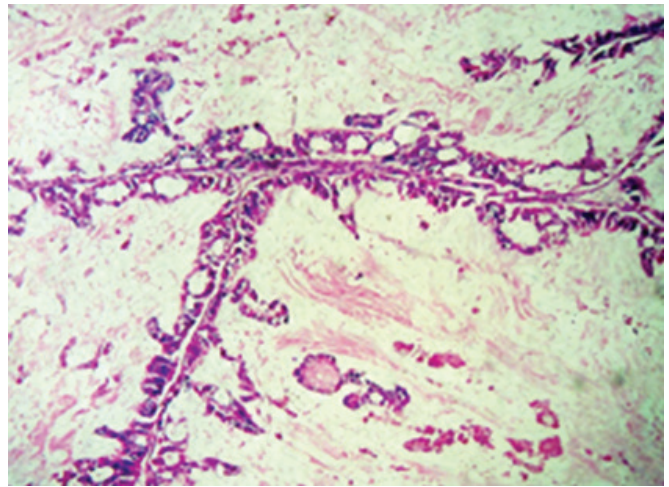

**Figure 3b:** Mucinous cystadenocarcinoma. Photomicrograph showing malignant glands filled with mucin and lined by cells with stratified and hyperchromatic nuclei. (H&E)



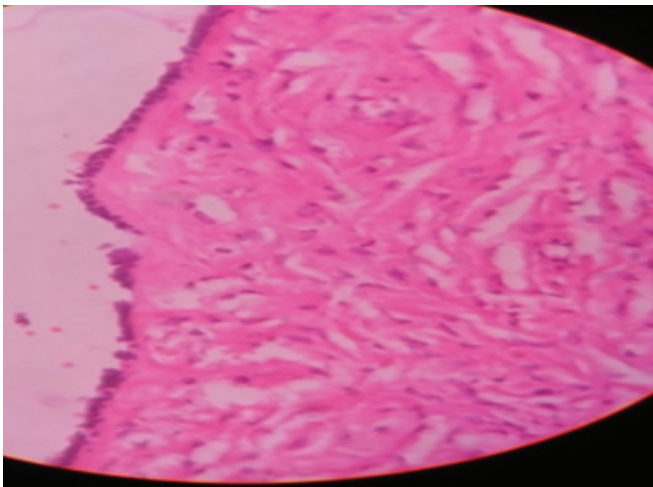

**Fig 2b:** Serous cyst adenoma 40X H&E



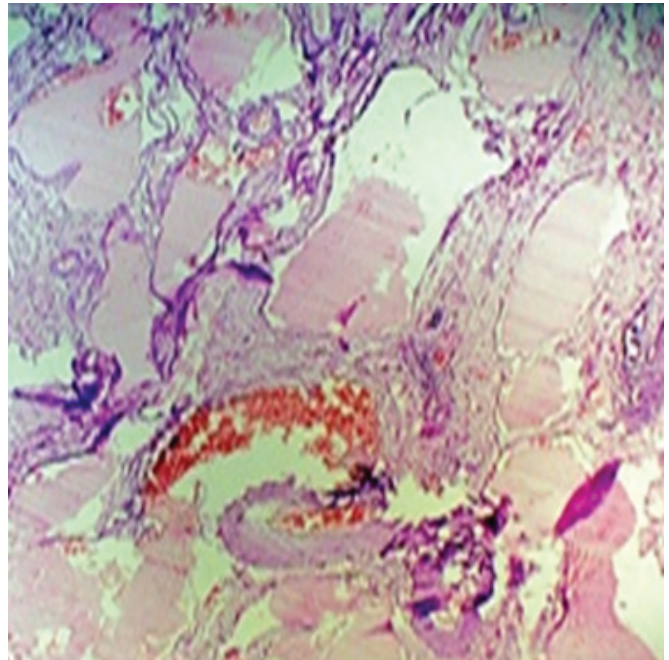

**Figure 4:** Lymphangioma. Photomicrograph showing large dilated lymphatic channels within the ovarian stroma.



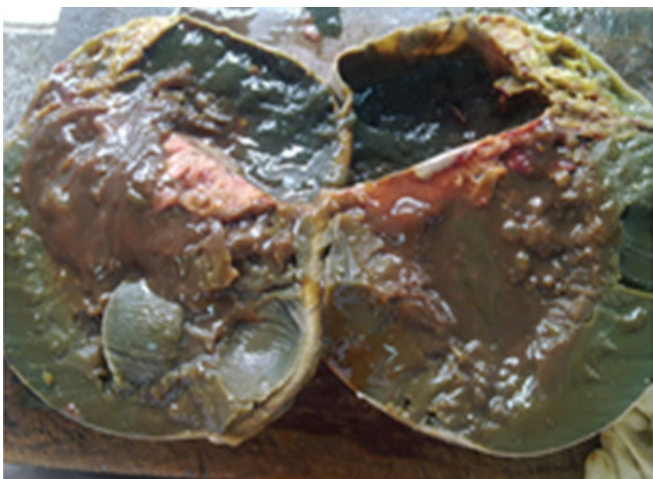

**Figure 3a:** Mucinous cystadenocarcinoma. Cut section showing solid and cystic areas filled with mucinous material.